

CASE REPORT

Mikulicz's Disease With Immune Thrombocytopenia: A New Immunoglobulin G4-Mediated Disorder and Literature Review

Shu LI  , Cong DENG  , Jinwei CHEN  , Fen LI  *Department of Rheumatology and Immunology, The Second Xiangya Hospital, Central South University, Changsha, China***ABSTRACT**

Mikulicz's disease (MD), an immunoglobulin G4 (IgG4)-related disease, is a fibrosis-associated inflammatory disease characterized by painless bilateral swelling of lacrimal and salivary glands. Although thrombocytopenia is associated with many rheumatologic disorders, it is rare in IgG4-related MD. This novel study aims to report a rare case of IgG4-related MD complicated with severe autoimmune thrombocytopenia without any hematological malignancies and review all cases of IgG4-related disease associated with thrombocytopenia in the literature.

Keywords: Immunoglobulin G4-related disease; Mikulicz's disease; thrombocytopenia.

Immunoglobulin G4 (IgG4)-related Mikulicz's disease (MD) is an immune-mediated fibro-inflammatory condition of unknown etiology characterized by the swelling of multiple exocrine glands including lacrimal, salivary, and parotid glands.^{1,2} Immune thrombocytopenia is common in many autoimmune diseases. However, IgG4-related MD is rarely associated with immune thrombocytopenia and its pathogenic mechanism remains largely unclear. To our knowledge, only one case has been reported to date in the literature. In that case, the patient developed severe thrombocytopenia after autologous peripheral blood stem cell transplantation (PBSCT) for multiple myeloma (MM).³ This novel study aims to report the case of a 48-year-old male patient suffering from MD with severe immune thrombocytopenia without hematological malignancies and review all reported cases of IgG4-related disease (IgG4-RD) with thrombocytopenia.

CASE REPORT

A 48-year-old male patient was admitted to our department with enlarged lacrimal and parotid glands associated with thrombocytopenia. He underwent resection for bilateral swelling of submandibular glands three years ago. The pathological examination revealed no tumor cells or focal lymphocytic infiltration. However, he repeatedly had enlarged lacrimal and parotid glands and dry mouth, without dry eye or arthralgia. He was then diagnosed with Sjögren syndrome (SS) and received anti-rheumatic treatment with hydroxychloroquine and Tripterygium wilfordii (a traditional Chinese medicine having definite effects on autoimmune and inflammatory diseases) for two years. However, the patient suffered from repeated recurrences of enlarged glands and presented with thrombocytopenia after two years. Physical examination revealed nontender bilateral swelling of lacrimal and

Received: June 10, 2018 **Accepted:** November 10, 2018 **Published online:** November 30, 2018

Correspondence: Fen Li, MD. Department of Rheumatology and Immunology, The Second Xiangya Hospital, Central South University, 410008 Changsha, China.
Tel: 073185295255 e-mail: lifen0731@csu.edu.cn

Citation:

Li S, Deng C, Chen J, Li F. Mikulicz's disease with immune thrombocytopenia: a new immunoglobulin g4-mediated disorder and literature review. Arch Rheumatol 2019;34(3):343-347.

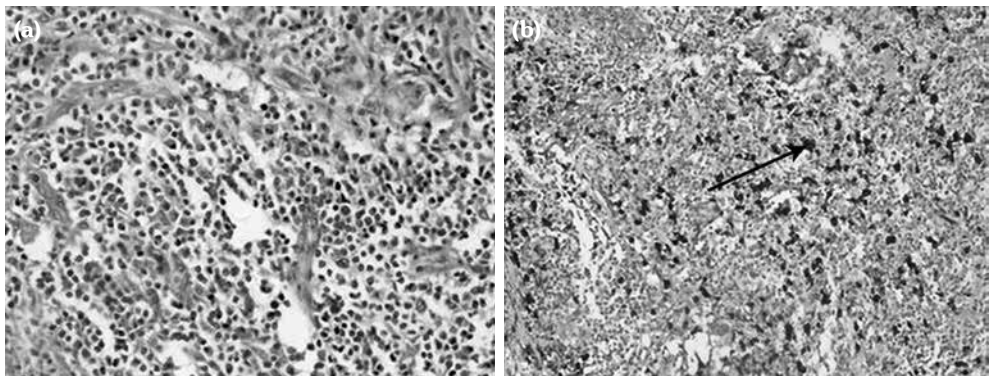

Figure 1. Histological findings of submandibular glands. **(a)** Massive infiltration of lymphocytes and plasma cells in submandibular gland tissue (H-E×400); **(b)** Fibrosis with marked involvement of immunoglobulin G4+ plasma cells in submandibular gland tissue (indicated by an arrow, H-E×400).

salivary glands (about 2×1.2 cm²) and of multiple superficial lymph nodes. Laboratory studies showed severe thrombocytopenia (platelet [PLT] 6×10⁹/L, normal range 100-300×10⁹/L), serum IgG4 4.52 g/L (normal range 0.030-2.010 g/L), and negative angiotensin-converting enzyme and autoantibodies. The ophthalmological examination excluded dry eye. No focal lymphocytic infiltration was found in the biopsy of labial glands. Bone marrow cytology and biopsy results were normal. Subsequent positron emission tomography and computed tomography scan images showed

abnormal glucose accumulation in several superficial lymph nodes, particularly left axillary lymph nodes (maximum standardized uptake value 11), suggesting a likelihood of lymphoma. The patient then underwent a biopsy of the swollen lymph node in the left armpit region. The pathological examination showed reactive hyperplasia of lymph nodes. Furthermore, the IgG4 immunohistochemical staining of the submandibular gland was performed. As shown in Figure 1, the pathological examination revealed IgG4⁺ cells >10/high-power field (HPF), and a

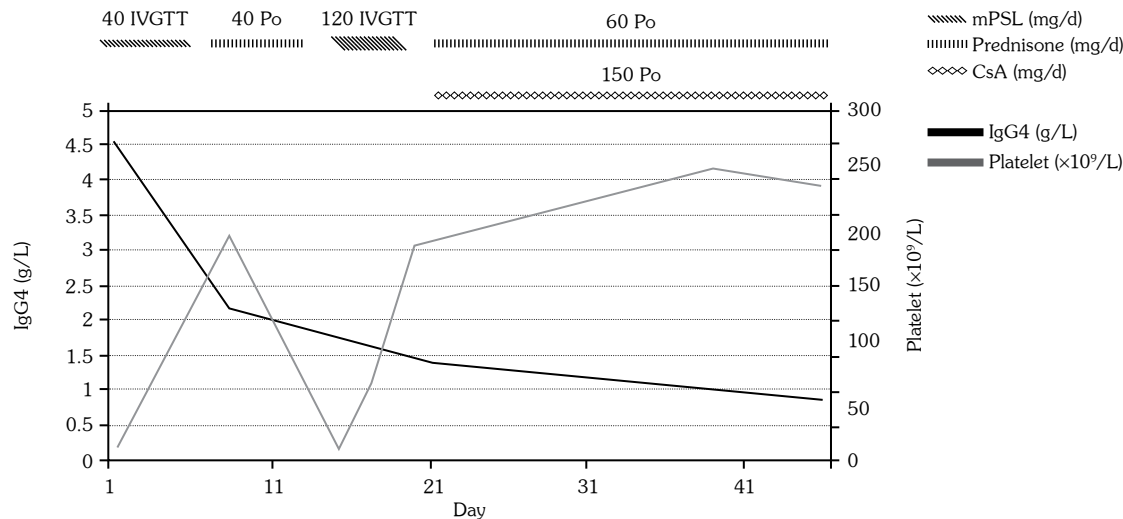

Figure 2. Patient's clinical course including changes in laboratory findings. Treatment with steroids and cyclosporine resulted in a gradual increase in platelet count and a decrease in immunoglobulin G4 level in peripheral blood.

IVGTT: Intravenous glucose tolerance test; Po: Per os; mPSL: Methylprednisolone; CsA: Cyclosporin A.

proportion of IgG4⁺/IgG⁺ plasma cells >50%. The final diagnosis was IgG4-related MD with immune thrombocytopenia. The patient was given intravenous 40 mg methylprednisolone for seven days. The swelling of glands reduced, and the PLT count recovered to the normal level ($193 \times 10^9/\text{L}$). The patient was treated with 40 mg oral prednisone for seven days. Unexpectedly, he had repeated recurrences of the swelling of glands with severe thrombocytopenia ($10 \times 10^9/\text{L}$). Then, the patient received 120 mg methylprednisolone for five days. The swelling of glands narrowed again, and the PLT count slowly increased ($56 \times 10^9/\text{L}$). The patient was given 60 mg prednisone and 150 mg cyclosporine. The swollen glands reduced to normal size, and the serum IgG4 level and PLT count returned to normal level in 1.5 months (Figure 2). A written informed consent was obtained from the patient according to the institutional guidelines.

DISCUSSION

Immunoglobulin G4-related MD, a fibrosis-associated inflammatory disease characterized by painless bilateral swelling of the lacrimal and salivary glands, is diagnosed based on the presence of a high serum concentration of IgG4 (>135 mg/dL) or histopathological findings of IgG4⁺ plasma cell infiltration in swollen lacrimal, parotid, or submandibular glands (IgG4⁺ plasma cells/IgG⁺ plasma cells >40%, IgG4⁺ plasma cells >10/HPF).^{4,5} MD is frequently misdiagnosed due to clinical features similar to those of SS.^{6,7} The biopsy of swollen glands and serum IgG4 testing helped in differential diagnosis between the two diseases.^{4,8} SS complicated with thrombocytopenia is common, while MD associated with thrombocytopenia is extremely rare.⁹ Only one case with MM has been reported to date in the literature. In that case, the patient developed severe thrombocytopenia after autologous PBSCT for MM.³ This study reported the first case of IgG4-related MD with immune thrombocytopenia without hematologic malignancies. In the present case, the diagnosis of IgG4-related MD was confirmed by the pathological examination of submandibular glands. Immunohistochemistry revealed IgG4⁺ plasma cell infiltration in swollen submandibular glands (IgG4⁺ cells >10/HPF and a proportion

of IgG4⁺/IgG⁺ plasma cells >50%). Patient's response to steroid therapy was good. However, the PLT count of the patient decreased immediately after steroid reduction and returned to normal after treatment with a high dose of steroids and cyclosporine, suggesting that the steroid dose was recommended to be high and immunosuppressive agents could help in reducing the dose of steroids for the patient suffering from IgG4-related MD with thrombocytopenia. The pathogenic mechanism of thrombocytopenia in IgG4-related MD is largely unclear. In the present case, serum anti-SS type A, anti-SS type B, anti-deoxyribonucleic acid, and anti-nuclear antibodies were all negative. Considering that *Helicobacter pylori* (*H. pylori*) infection could contribute to IgG4-RD and thrombocytopenia,¹⁰ the *H. pylori* IgG was detected and 13C-urea breath test was performed. All these tests were negative. The study investigated whether thrombocytopenia was associated with increased IgG4. However, IgG4 was not detected in bone marrow tissue using immunohistochemistry. The PLT antibody in immune thrombocytopenia belonged mainly to the IgG1 and IgG3 subclasses of immunoglobulin.^{11,12} It was presumed that thrombocytopenia might be due to the presence of anti-PLT antibody of other subclasses of IgG such as IgG1 or IgG3. Unfortunately, this was just a speculation because anti-PLT antibodies or IgG subclass were not detected before treatment. All cases of IgG4-RD associated with thrombocytopenia in the literature were reviewed. IgG4-RD associated with thrombocytopenia was first described by Nakamura in a patient with autoimmune pancreatitis in 2003.¹³ Since then, only nine IgG4-RD cases complicated with thrombocytopenia have been reported (Table 1). All the cases responded well to steroid treatment. The mechanisms of thrombocytopenia is complicated in these reported cases. One reason for thrombocytopenia might be the presence of anti-PLT antibody,^{10,14} or IgG subclass (IgG1/3/4) of PLT antibody^{3,13,15-17} or autoantibody against a disintegrin and metalloproteinase with thrombospondin motifs 13^{18,19}. Another reason is the *H. pylori* infection that could lead to a decrease in PLT count.^{10,16} In addition, impaired immunity due to autologous transplantation might also account for autoimmune thrombocytopenia.³

Table 1. Summary of cases of reported IgG4-RD with thrombocytopenia

Author	IgG4-RD	Possible mechanism of thrombocytopenia	Treatment	Outcome
Sakurai et al. ³	MD	Impaired immunity due to autologous transplantation; Platelet-associated IgG was positive	Immunoglobulin mPSL	Improvement
Takasumi et al. ¹⁰	IgG4-RD with PBC	PBC related autoantibodies; Platelet-associated IgG was positive; HP infection	mPSL	Improvement
Nakamura et al. ¹³	AIP	Platelet-associated IgG was positive	Prednisolone	Improvement
Fukushima et al. ¹⁵	AIP	Platelet-associated IgG was positive; Antiplatelet antibody was positive	Prednisolone	Improvement
Murase et al. ¹⁶	AIP	PLT associated IgG was positive; HP infection	Prednisolone	Improvement
Morimoto et al. ¹⁷	AIP TIN With MPGN	Platelet-associated IgG was positive; The released CA II would form immune complexes causing ITP	Prednisolone	Died
Saeki et al. ¹⁸	IgG4-RD with TTP	IgG4 autoantibody against ADAMTS 13	Prednisolone; Plasmapheresis	Improvement
Foguem et al. ¹⁹	AIP with TTP	Large vWF multimers in TTP; Autoantibodies against ADAMTS 13's	mPSL Plasmapheresis Vincristin Rituximab	Improvement
Shimazuet al. ¹⁴	IgG4-RD with AIN	Autoantibodies against platelet surface proteins	Prednisolone	Improvement

IgG4-RD: Immunoglobulin G4-related disease; MD: Mikulicz's disease; mPSL: Methylprednisolone; PBC: Primary biliary cirrhosis; AIP: Autoimmune pancreatitis; PLT: Platelet; HP: Helicobacter pylori; TIN: Tubulointerstitial nephritis; MPGN: Membranoproliferative glomerulonephritis; CA: Caronic anhydride; ITP: Idiopathic thrombocytopenic purp; TTP: Thrombotic thrombocytopenic purpura; vWF: von Willebrand factor; ADAMTS 13: A disintegrin and metalloproteinase with thrombospondin motif 13; AIN: Autoimmune neutropenia.

In summary, this novel study described a rare case of IgG4-related MD complicated with autoimmune thrombocytopenia without any hematologic malignancies. Although IgG4-related MD had a favorable response to steroid therapy, the steroid dose was recommended to be high and immunosuppressive agents helped in reducing the dose of steroids for the patient suffering from IgG4-related MD with thrombocytopenia.

Declaration of conflicting interests

The authors declared no conflicts of interest with respect to the authorship and/or publication of this article.

Funding

This work was supported by grants from the National Natural Science Foundation of China Youth Fund (No. 81302567).

REFERENCES

- Kamisawa T, Zen Y, Pillai S, Stone JH. IgG4-related disease. *Lancet* 2015;385:1460-71.
- Himi T, Takano K, Yamamoto M, Naishiro Y, Takahashi H. A novel concept of Mikulicz's disease as IgG4-related disease. *Auris Nasus Larynx* 2012;39:9-17.
- Sakurai C, Ohashi K, Sakaguchi K, Hishima T, Kamata N, Akiyama H, et al. Mikulicz's disease with severe thrombocytopenia following autologous stem cell transplantation in a multiple myeloma patient. *Int J Hematol* 2009;90:532-6.
- Takahashi H, Yamamoto M, Tabeya T, Suzuki C, Naishiro Y, Shinomura Y, et al. The immunobiology and clinical characteristics of IgG4 related diseases. *J Autoimmun* 2012;39:93-6.
- Stone JH, Khosroshahi A, Deshpande V, Chan JK, Heathcote JG, Aalberse R, et al. Recommendations for the nomenclature of IgG4-related disease and its individual organ system manifestations. *Arthritis Rheum* 2012;64:3061-7.
- Yao Q, Wu G, Hoschar A. IgG4-related Mikulicz's disease is a multiorgan lymphoproliferative disease distinct from Sjögren's syndrome: a Caucasian patient and literature review. *Clin Exp Rheumatol* 2013;31:289-94.
- Fragoulis GE, Zampeli E, Moutsopoulos HM. IgG4-related sialadenitis and Sjögren's syndrome. *Oral Dis* 2017;23:152-6.

8. Avincsal MO, Zen Y. The Histopathology of IgG4-Related Disease. *Curr Top Microbiol Immunol* 2017;401:45-60.
9. Choung BS, Yoo WH. Successful treatment with intravenous immunoglobulin of severe thrombocytopenia complicated in primary Sjögren's syndrome. *Rheumatol Int* 2012;32:1353-5.
10. Takasumi M, Miyata M, Kuroda M, Terashima K, Abe K, Takahashi A, et al. Overlap of IgG4-related Disease and Primary Biliary Cirrhosis Complicated with Autoimmune Thrombocytopenia. *Intern Med* 2016;55:1387-92.
11. Huh HJ, Park CJ, Kim SW, Han SH, Jang S, Chi HS. Flow cytometric detection of platelet-associated immunoglobulin in patients with immune thrombocytopenic purpura and nonimmune thrombocytopenia. *Ann Clin Lab Sci* 2009;39:283-8.
12. Teeling JL, Jansen-Hendriks T, Kuijpers TW, de Haas M, van de Winkel JG, Hack CE, et al. Therapeutic efficacy of intravenous immunoglobulin preparations depends on the immunoglobulin G dimers: studies in experimental immune thrombocytopenia. *Blood* 2001;98:1095-9.
13. Nakamura A, Funatomi H, Katagiri A, Katayose K, Kitamura K, Seki T, et al. A case of autoimmune pancreatitis complicated with immune thrombocytopenia during maintenance therapy with prednisolone. *Dig Dis Sci* 2003;48:1968-71.
14. Shimazu Y, Uchiyama T, Mizumoto C, Takeoka T, Tsuji M, Tomo K, et al. Concurrent Autoimmune Neutropenia and Idiopathic Thrombocytopenic Purpura Associated with IgG4-related Disease. *Intern Med* 2018;57:1911-6.
15. Fukushima H, Katou E, Nagayama K, Shirachi A, Sata M. A case of autoimmune pancreatitis complicated with immune thrombocytopenia. *Nihon Shokakibyo Gakkai Zasshi* 2006 ;103:661-6.
16. Murase K, Matsunaga T, Hayashi T, Ishiwatari H, Araki N, Iyama S, et al. Successful treatment of autoimmune pancreatitis complicated with autoimmune thrombocytopenia and interstitial pneumonia by prednisolone. *Intern Med* 2008;47:1033-8.
17. Morimoto J, Hasegawa Y, Fukushima H, Uesugi N, Hisano S, Saito T, et al. Membranoproliferative glomerulonephritis-like glomerular disease and concurrent tubulointerstitial nephritis complicating IgG4-related autoimmune pancreatitis. *Intern Med* 2009;48:157-62.
18. Saeki T, Ito T, Youkou A, Ishiguro H, Sato N, Yamazaki H, et al. Thrombotic thrombocytopenic purpura in IgG4-related disease with severe deficiency of ADAMTS-13 activity and IgG4 autoantibody against ADAMTS-13. *Arthritis Care Res (Hoboken)* 2011;63:1209-12.
19. Foguem C, Boruchowicz A, Cuingnet P, Kyndt X. Thrombotic thrombocytopenic purpura (TTP) leading to pseudotumour's autoimmune pancreatitis (AIP): a case report. *Pancreatology* 2013;13:90-4.